Thursday, December 22, 11

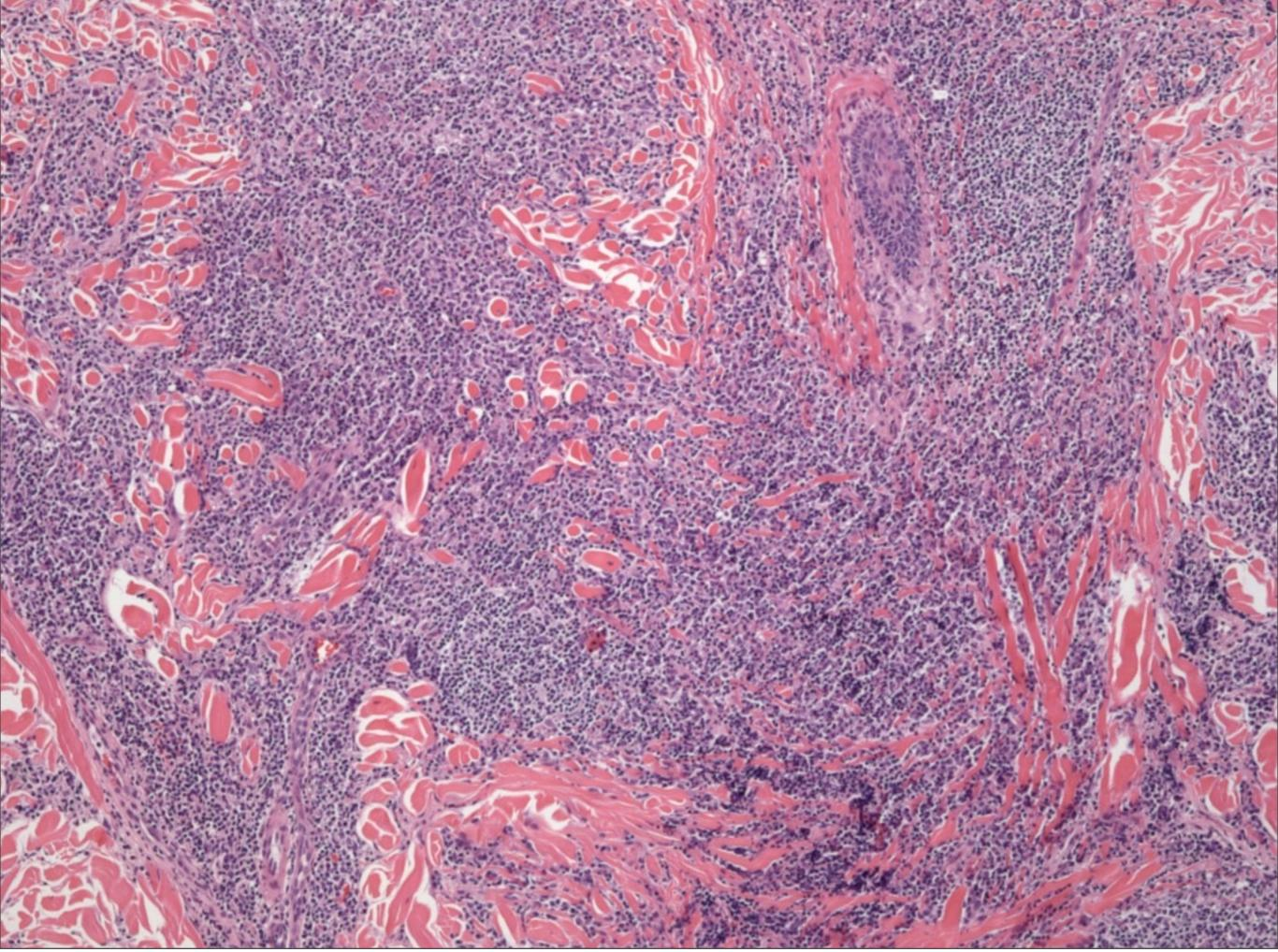

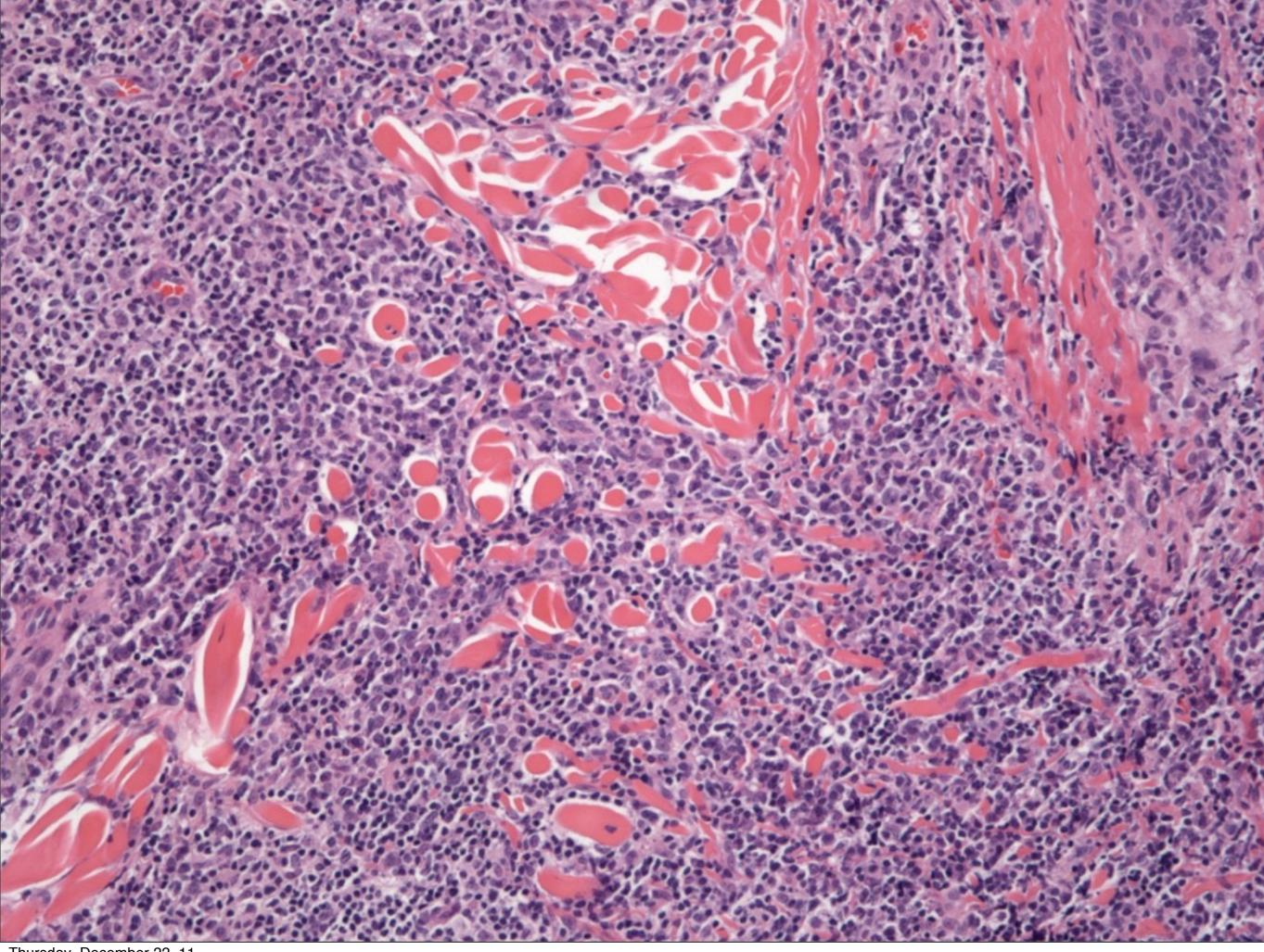

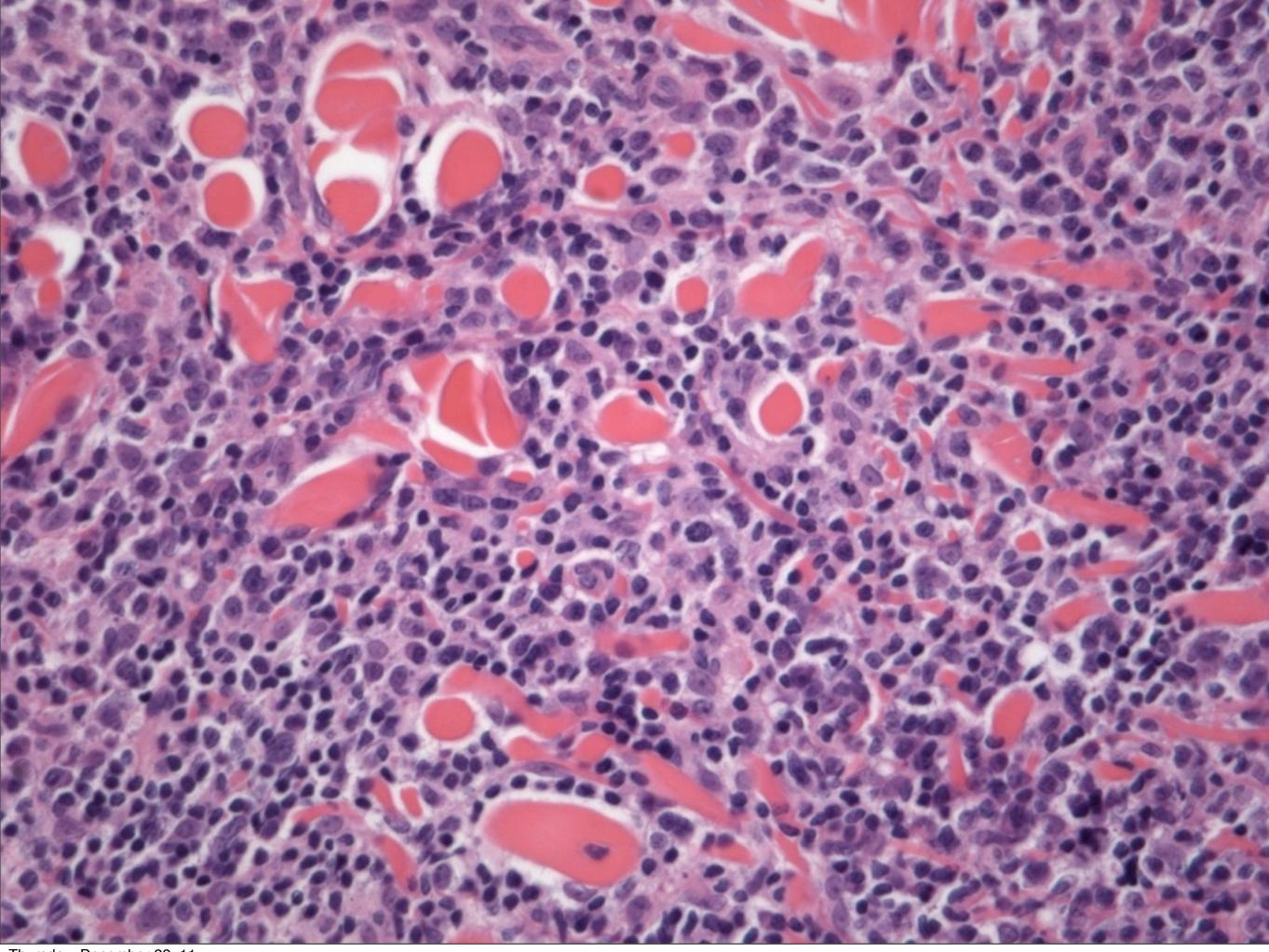

Thursday, December 22, 11







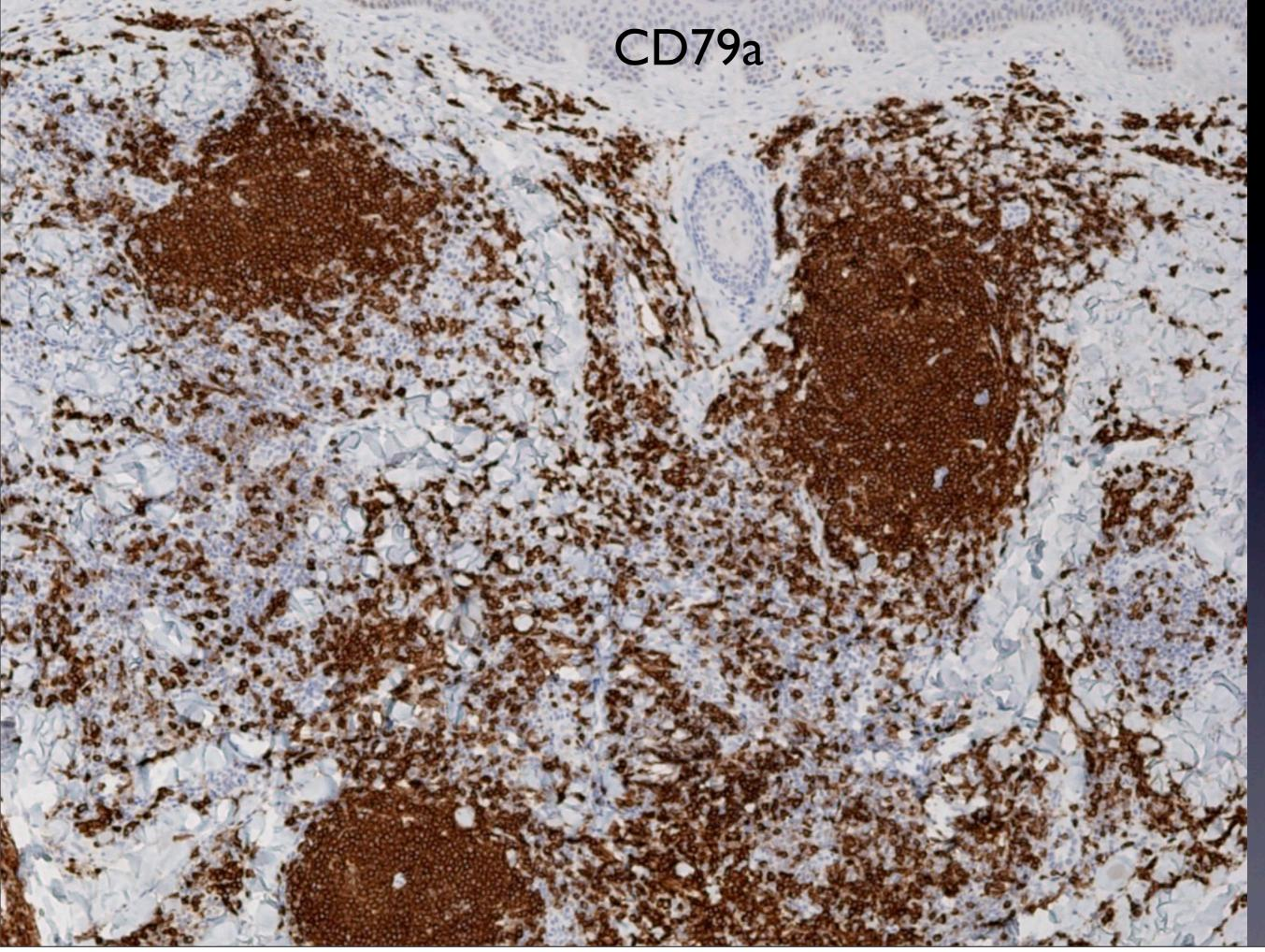

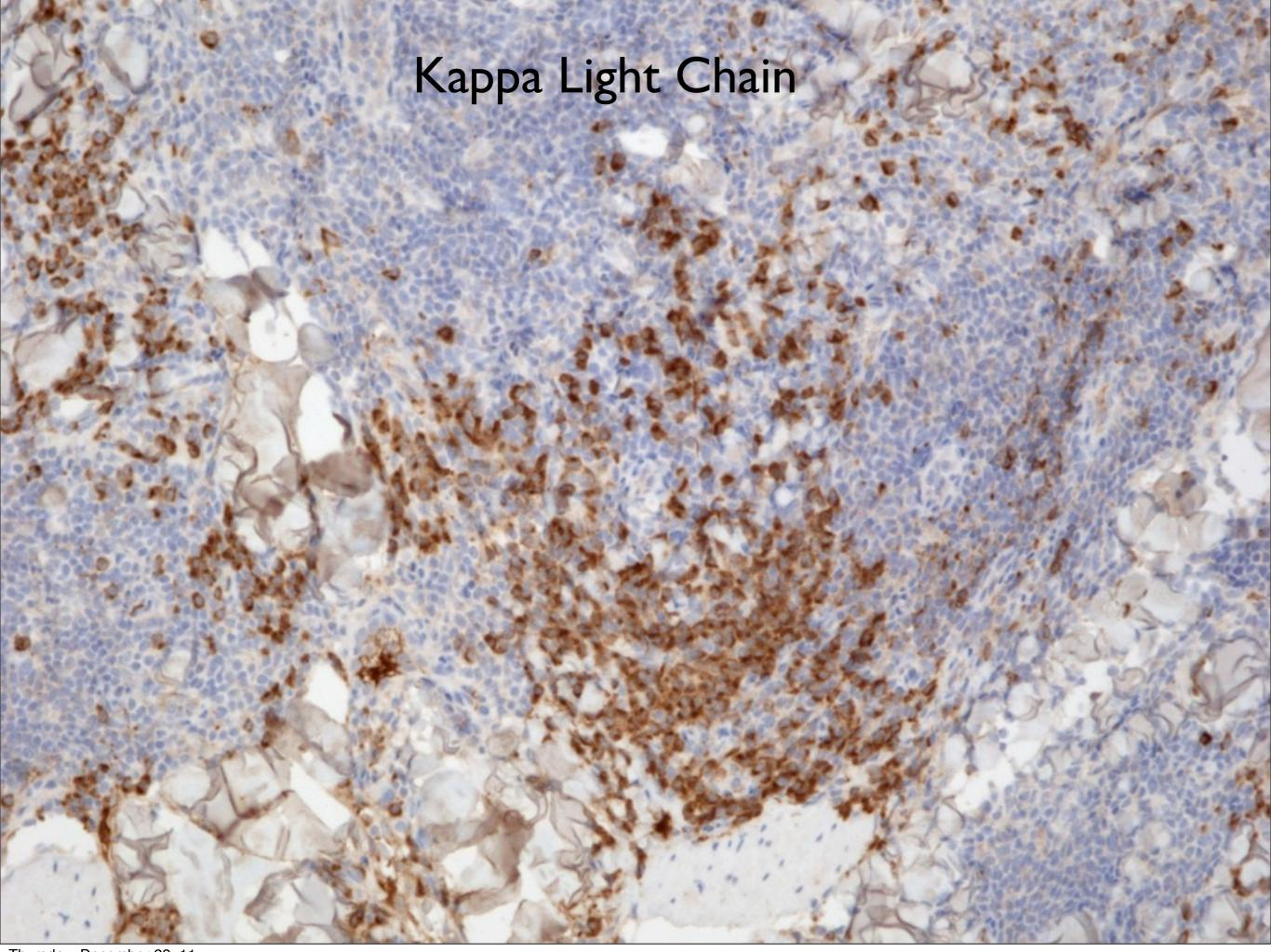

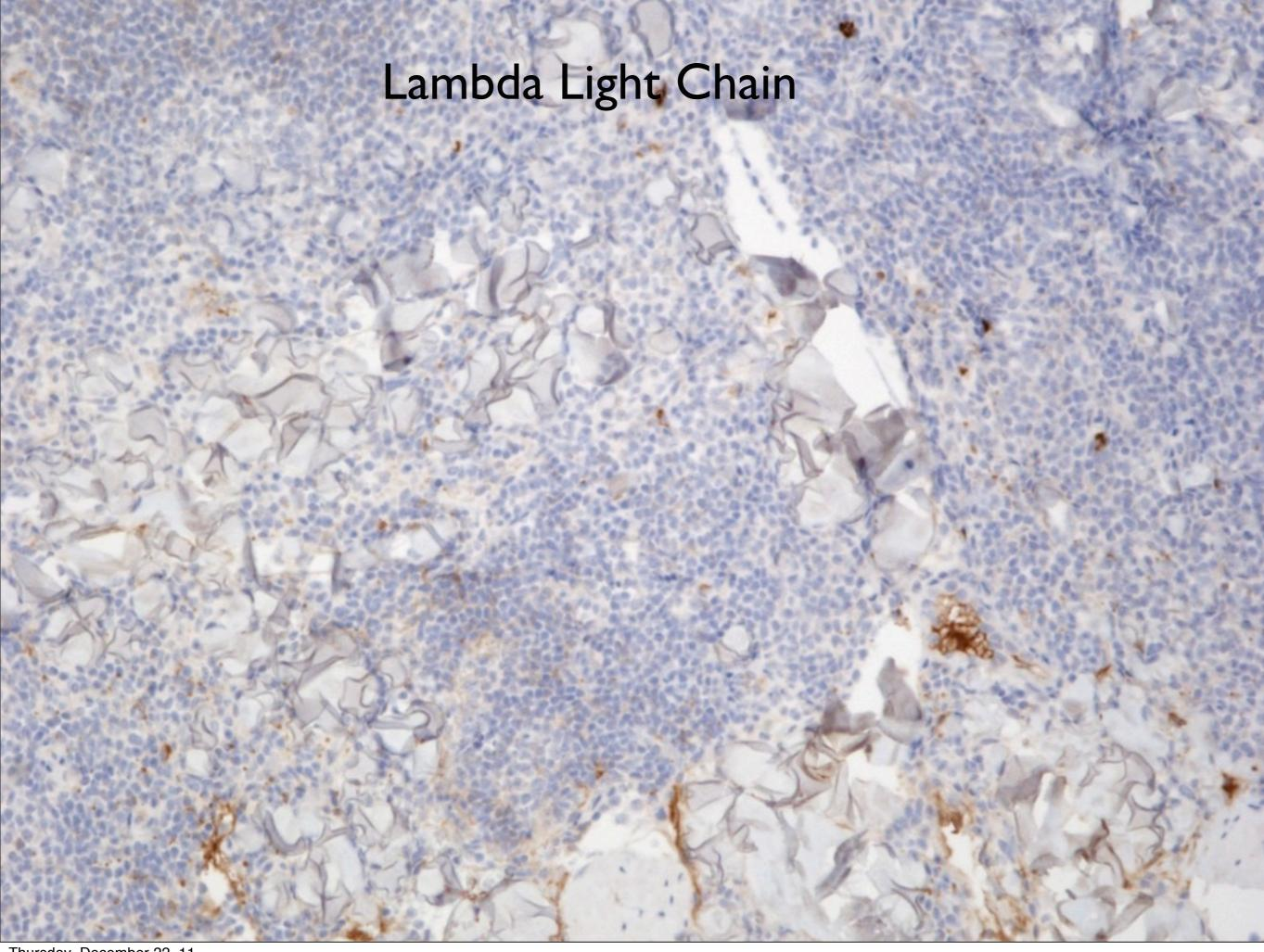

Cutaneous B-Cell Lymphoma Marginal Zone Type

